ISSN: 2578-4633

Takayasu Arteritis in a Female- A Rare Case Report from Rural India

Tandon MS* and Singh V

Consultant physician and Echocardiologist, Shrimad Rajchandra Hospital, India

*Corresponding author: Dr. Mohit singh Tandon, Consultant physician and Echocardiologist, Shrimad Rajchandra Hospital, Dharampur, Valsad, Gujarat, India, 396050, Tel: +91-9737381110; Email mstandon1983@gmail.com

Case Report

Volume 2 Issue 4

Received Date: August 13, 2018 **Published Date**: October 11, 2018

Abstract

Takayasu arteritis is a rare large vessel vasculitis of autoimmune origin usually affecting young women. Here we describe a young female who presented primarily for dyspnea, polymyalgia, tingling sensation of limbs and headache since 1 year. She was diagnosed with Takayasu arteritis. Her evaluation revealed pulseless radial, brachial arteries and hypertension Computed tomography based aortic angiography revealed critical stenosis and surrounding inflammation in the branches of aorta. This case highlights how the diagnosis may be delayed due to nonspecific symptoms and how symptoms of early and late stage may coexist in the patient. Early diagnosis requires high degree of suspicion, delay in diagnosis can lead to critical stenosis and obstruction of aorta and it's branches requiring surgical intervention.

Keywords: Takayasu Arteritis; Aortic Angiography; Subclavian Artery; Coronary Artery Stenosis; Diagnosis.

Case Summary

A 37 year old female was brought to us with symptoms of easy fatiguibility, tingling in all 4 limbs, dyspnea on exertion NYHA grade 2, headache and dizziness on and off since 2 years.

The patient had been treated at a private nursing home a year back for similar complains and was diagnosed to have severe anemia for which in the last 1 year she received 3 units of packed RBC infusion, exact etiology of anemia was not investigated but the patient did give h/o menorrhagia. Presently she was on few multivitamins and hematinics.

She denied prolong fever, loss of weight, angina or syncope. Her physical examination revealed her to be conscious, alert, pale but when we tried to take BP we were unable to obtain it by palpatory or auscultatory method in both arms, we noticed that both her radial and brachial arteries are not palpable, the extremities were not cold and there was no evidence of gangrene, the patient on lead questioning gave history of intolerance of hands to cold weather but no h/o classical raynauds phenomena. Her BP recorded in both lower limbs was right popliteal-170/90 mmhg, left popliteal-164/90 mmhg. Pulses of lower extremity were well felt bilaterally.

There was also a bruit palpated over right carotid artery.

Rest of the systemic examination was within normal limits.

Her blood investigations revealed moderate anemia, microcytic, hypochromic with raised ESR (110) and CRP (59), her ECG showed normal sinus rhythm, her trans thoracic echocardiography revealed normal size and functioning heart chambers.

In v/o pulseless arteries and a palpable bruit, CT showed "diffuse angiography was done which circumferential thickening with abnormal enhancement and adjacent fat inflammation noted in the right brachicephalic trunk and 5 to 6 cm segment of the proximal part of the right subclavian artery, common carotid artery causing severe luminal narrowing upto 80 to 85%. Similar findings were also observed in left subclavian artery, common carotid artery and involvement of left vertebral artery causing severe luminal narrowing." Thoracic, abdominal aorta and renal arteries were normal in structure and calibre (Figures 1-3).

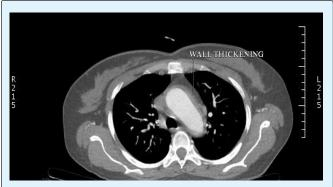

Figure 1: Shows diffuse circumferential wall thickening with adjacent fat inflammation of Arch of aorta.

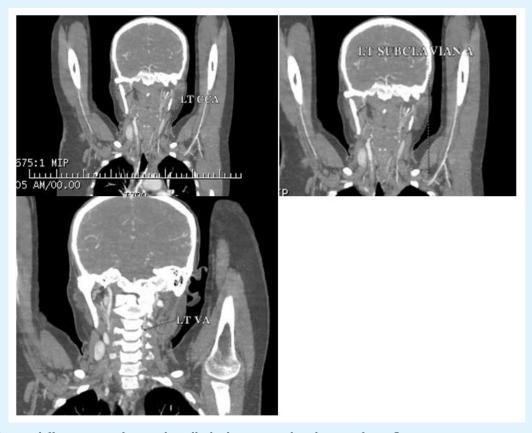

Figure 2: Shows diffuse circumferential wall thickening with adjacent fat inflammation causing severe luminal narrowing of left common carotid, subclavian and vertebral artery respectively.

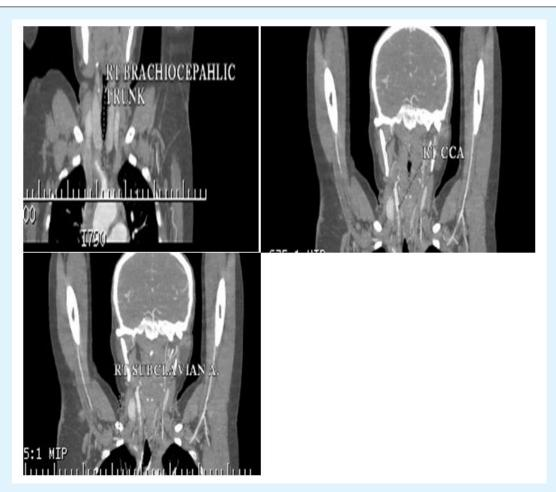

Figure 3: Shows diffuse circumferential wall thickening with adjacent fat inflammation causing severe luminal narrowing of right brachiocephalic trunk, common carotid and subclavian artery respectively.

The patient was suspected to have Type 1TA. As per the criteria of American college of rheumatology patient satisfied 4 criterias classifying her for TA. The patient had no e/o active pulmonary tuberculosis and HIV and hepatitis b was ruled out following which she was started on tablet prednisolone at 1 mg/kg dose along with low dose weekly methotrexate at 5 mg weekly.

For control of hypertension she was started on tab diltiazem 30 mg TDS and tab benidipine 4 mg BD.

After 3 days of observation the patient was discharged with reduction in her symptoms of fever, myalgia and fatigue and a BP of 140/90 mmhg recorded in lower limbs.

On her follow up after 7 days the patient reported improvement in her symptoms of dizziness, blurring of

vision, headache and some improvement in her headaches. Her follow up Hemoglobin had improved and inflammatory markers showed reduction (ESR 30 and CRP 17).

We plan to refer her to a vascular surgeon for opinion regarding the feasibility of surgical revascularization and its optimal timing.

Discussion

Takayasu arteritis is a rare, systemic, inflammatory large-vessel vasculitis of unknown etiology that most commonly affects women of childbearing age. It is defined as "granulomatous inflammation of the aorta and its major branches" by the Chapel Hill Consensus Conference on the Nomenclature of Systemic vasculitis [1].

Takayasu arteritis is believed to be a rare disease of young females of reproductive age group, with its incidence varying from 1 to 2 per million in Japan to 2 per million in Kuwait and 0.4 to 1.5 per million in European region, it has a worldwide distribution but is more common among females of Asian origin. In recent years there has been increased reporting from the European region also. The prevalence reported is highest in Japan that is 40/million [1].

The exact etiological and predisposing factor for TA is still to be identified. It is largely believed to be an autoimmune response primarily cell mediated influenced by environmental and genetic factors. Also an autoimmune basis is suspected because it tends to occur in various autoimmune disorders like systemic lupus erythematosis, rheumatoid arthritis, wegners granulomatosis, inflammatory bowel disease etc [2] also a possible relation between myocobacterium tuberculosis and TA has been proposed though not well substantiated [3].

It is hypothesised that in response to an unknown stimulus, aortic tissue expresses heat shock protein HSP-65, which in turn induces Major Histocompatibility Class I Chain-Related A (MICA) on vascular cells. As a result of this $\gamma\delta$, $\alpha\beta$ T cells and NK (natural killer) T cells get activated and target this molecule by releasing perforin which initiates vascular inflammation, further release of proinflammatory cytokines leads to recruitment of mononuclear cells and further augmentation of

inflammation and vascular damage. This finally leads to acute inflammation, necroses, neo-vascularization, smooth muscle migration, intimal proliferation, and giant cell formation. It is also suspected that dendritic cells along with B lymphocytes may induce production of antiendothelial, anti-cardiolipin, and anti-aorta autoantibodies, which accentuates the inflammatory process [4].

Classically TA progresses through three stages

Stage 1: Marked by non specific constitutnal symptoms like fever, headache, myalgia, fatigue, night sweats and loss of weight.

Stage 2: Vasculitic stage marked by symptoms of tenderness over the affected artery, dyspnea, palpitations, headaches, hemoptysis. Other symptoms may include arm numbness, claudication, double vision, syncope, stroke, transient ischemic attacks, hemiplegia, and paraplegia.

Stage 3: Fibrotic, sclerotic or burnt out phase Characterized by remission of inflammation, symptoms due to arterial occlusions or stenosis may appear at this stage (so called pulseless disease) [5].

As the initial symptoms of the disease are nonspecific it requires high degree of suspicion and is often diagnosed late

Specific diagnostic criteria has been described by Ishikawa (Figure 4) [2] and America college of Rheumatology (Figure 5) [6].

Obligatory criterion

Age at disease onset <40 years or at onset of characteristic signs and symptoms of 1 month duration

Major criteria

Involvement of left mid-subclavian artery

Involvement of right mid-subclavian artery

Minor criteria

Raised ESR

Carotid artery tenderness

Hypertension

Aortic regurgitation or annuloaortic ectasia

Pulmonary artery lesions

Left mid-common carotid lesion

Distal brachiocephalic trunk lesion

Descending thoracic aorta lesion

Abdominal aorta lesion

Presence of two major criteria or one major and two or more minor criteria or at least four of the nine minor criteria (representing vessel involvement) is consistent with a diagnosis of Takayasu arteritis, with a sensitivity of 84% and specificity of 95%

ESR: Erythrocyte sedimentation rate

Figure 4: Ishikawa criteria for diagnosis of Takayasu arteritis.

- Age at disease onset <40 years: Development of symptoms or findings related to Takayasu arteritis <40 years of age
- Claudication of extremities: Development and worsening of fatigue and discomfort in muscles of ≥1 extremity while in use, especially the upper extremities
- Decreased brachial artery pulse: Decreased pulsation of one or both brachial arteries
- Blood pressure difference >10 mm Hg: Difference of >10 mm Hg in systolic blood pressure between arms
- Bruit over subclavian arteries or aorta: Bruit audible on auscultation over one or both subclavian arteries or abdominal aorta
- Arteriogram abnormality: Arteriographic narrowing or occlusion
 of the entire aorta, its primary branches, or large arteries in the
 proximal upper or lower extremities not due to arteriosclerosis,
 fibromuscular dysplasia, or similar causes; changes usually focal
 or segmental

The presence of >3 criteria is consistent with a diagnosis of Takayasu arteritis, with a sensitivity of 91% and specificity of 98%

Figure 5: American college of rheumatology diagnostic criteria for Takayasu arteritis.

There are no specific blood tests to diagnose TA, ESR and CRP may be elevated earlier in the course of disease but are nonspecific. While autoantibodies like RA, ANA, ANCA are as common as in general population while antibodies like antiaorta are seldom tested. Research suggests that VCAM-1 levels are significantly elevated in cases of TA specially in elderly compared to young cases thereby suggesting that in future it may serve as a biological marker for disease activity and help in early diagnosis of TA as age progresses. Other commonly observed non specific findings are hypoalbuminemia, increase globulin and fibrinogen levels [7].

Various modalities of imaging are now available to image aorta and its branches in TA including Colour Doppler and contrast enhanced ultrasound, conventional angiography, CT angiography and MR angiography.

Conventional angiography has been traditionally considered as the gold standard for diagnosis, However, multidetector CT angiography (CTA) has emerged as a reliable tool in non-invasive assessment of both luminal and mural lesions in the aorta and its main branches, which may facilitate the detection of vasculitis during the early phase of TA [7].

Based on angiographic findings TA is classified into 5 types (Figure 6) [8].

• Type I involves only the branches of the aortic arch.

- Type IIa involves ascending aorta, aortic arch and its branches.
- Type IIb affects ascending aorta, aortic arch and its branches, and thoracic descending aorta.
- Type III involves the descending thoracic aorta, the abdominal aorta and/or the renal arteries. The ascending aorta, the aortic arch and its branches are not affected.
- Type IV involves only the abdominal aorta and/or renal arteries.
- Type V has combined features of Type IIb and IV.

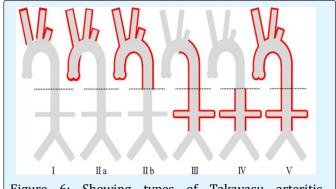

Figure 6: Showing types of Takayasu arteritis depending upon the extent and distribution of pathology.

Of these type V is most commonly seen. Management can be medical or surgical. 2 main aims of medical

therapy is to control inflammatory process and hypertension.

Corticosteroids form the mainstay of medical therapy which need to be given for prolong period, some patients who become either steroid dependent or are do not respond well to steroids are given cytotoxic drugs like methotrexate, azathioprine, cyclosporine.

Recently tocilizumab a humanized monoclonal antibody been proposed as a treatment for Takayasu arteritis through blockade of the soluble interleukin-6 (IL-6) receptor as IL-6 is a major component in the proinflammatory process of large-vessel vasculitis.

Critical stenotic lesions require surgical treatment either by angioplasty or surgical revascularisation.

Indications for surgical treatment are

- Renovascular stenosis causing hypertension
- Coronary artery stenosis leading to myocardial ischemia
- Extremity claudication induced by routine activity
- Cerebral ischemia and/or critical stenosis of 3 or more cerebral vessels
- Aortic regurgitation
- Thoracic or abdominal aneurysms larger than 5 cm in diameter
- Severe coarctation of the aorta

References

1. Onen F, Akkoc N (2017) Epidemiology of Takayasu arteritis. Presse Med 46(7-8 Pt 2): e197-e203.

- 2. Vaideeswar P, Deshpande JR (2013) Pathology of Takayasu arteritis: A brief review. Ann Pediatr Cardiol 6(1): 52-58.
- 3. Roberts JR, Monteagudo LA, Shah PA, Stitt R (2018) Takayasu Arteritis: Practice Essentials, Background, Pathophysiology.
- 4. Arnaud L, Haroche J, Mathian A, Gorochov G, Amoura Z (2011) Pathogenesis of Takayasu's arteritis: a 2011 update. Autoimmun Rev 11(1): 61-67.
- 5. Manfrini O, Bugiardini R (2006) Takayasu's arteritis: A case report and a brief review of the literature. Heart Int 2(1): 66.
- Arend WP, Michel BA, Bloch DA, Hunder GG, Calabrese LH, et al. (1990) The American College of Rheumatology 1990 criteria for the classification of Takayasu arteritis. Arthritis Rheum 33(8): 1129-1134.
- 7. Roberts JR, Monteagudo LA, Shah PA, Stitt R (2018) Takayasu Arteritis Workup: Approach Considerations, Diagnostic Criteria, Assessing Disease Activity.
- 8. Zhu FP, Luo S, Wang ZJ, Jin ZY, Zhang LJ, et al. (2012) Takayasu arteritis: imaging spectrum at multidetector CT angiography. Br J Radiol 85(1020): e1282-e1292.

